# Diagnosis?

# Basal Cell Carcinoma- Fibroepithelioma of Pinkus variant

# Clinical



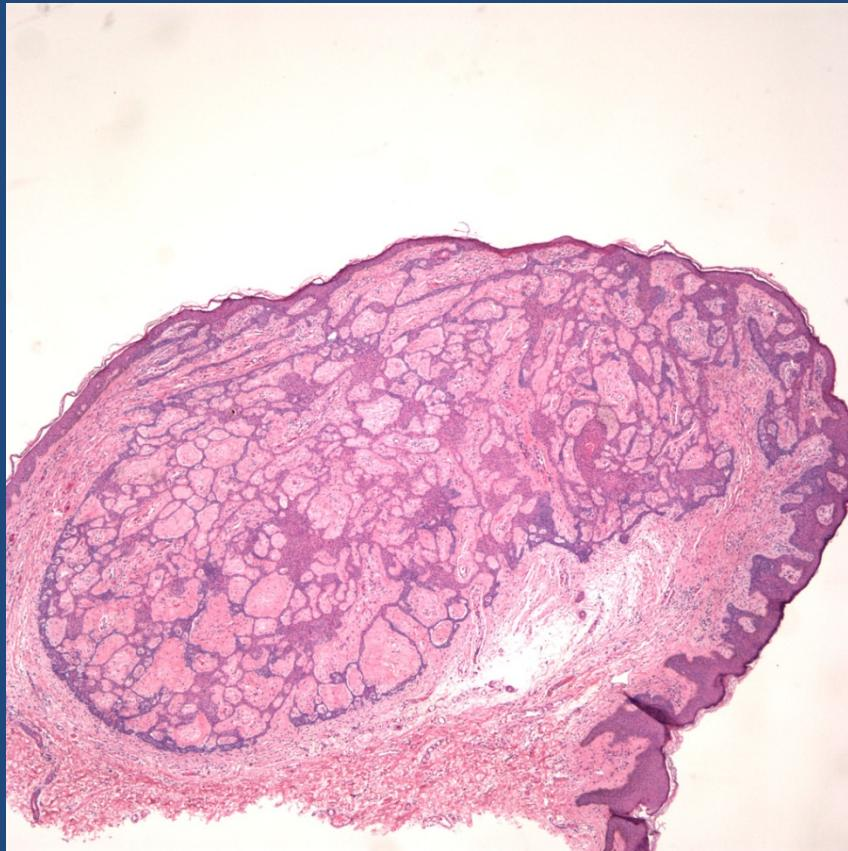

- Rare variant of Basal cell carcinoma
- Presents as soft nodular lesion, usually on back

# Histopathology



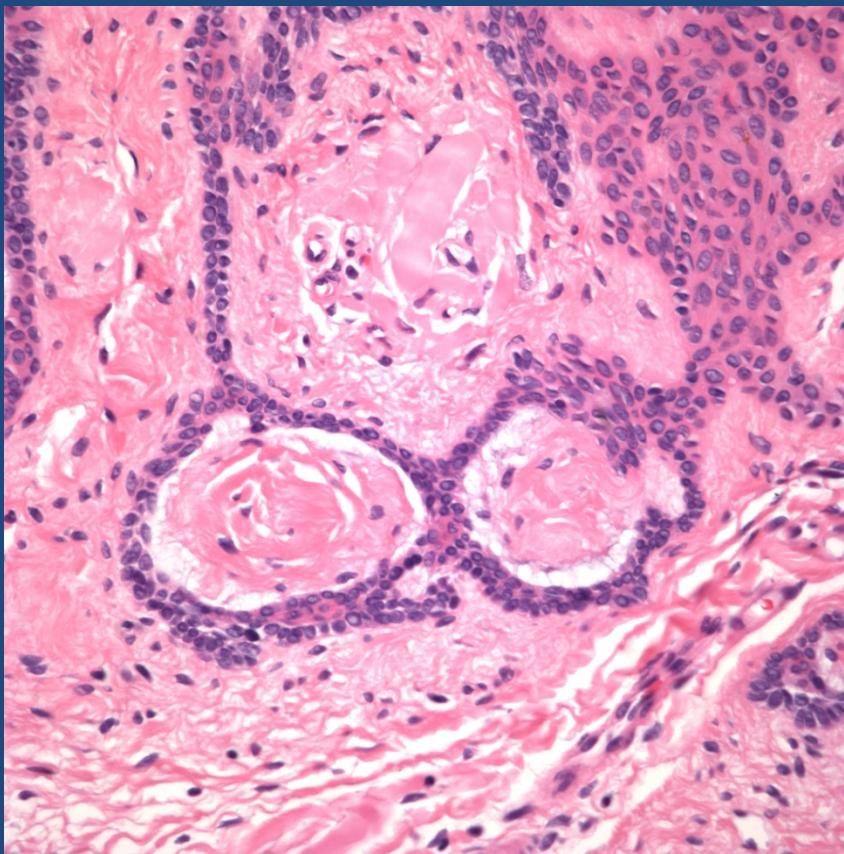

- Thin anastomosing strands of basaloid cells
- Loose myxoid stroma
- Merkel cells may be prominent



DERMATOPATHOLOGY  
INSTITUTE